



Anatomy Female



Anatomy Man



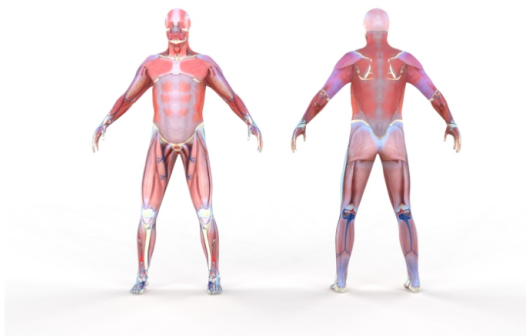

Anatomy Man Subdermal Skin



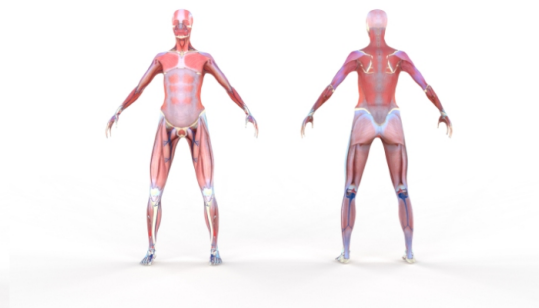

Anatomy Woman Subdermal Skin



Female Posed 02



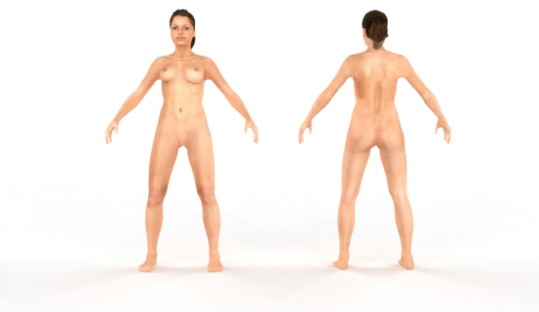

Female Posed 03



Female Posed 04

Female Posed 05



Female Posed 06

Man Posed 01



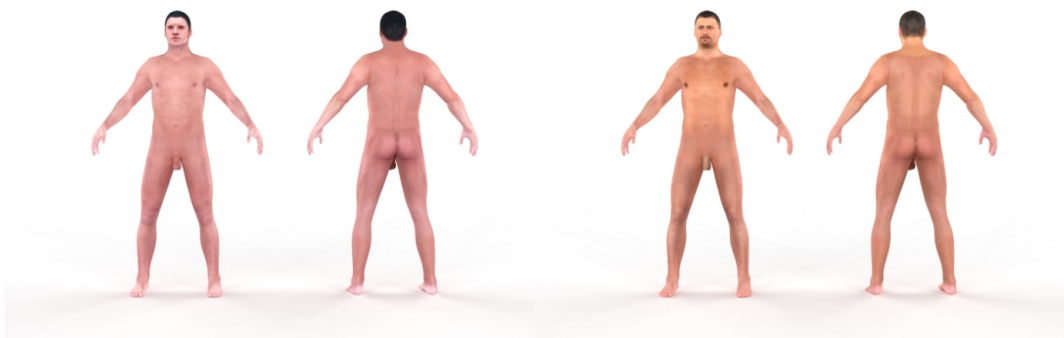

Man Posed 02

Man Posed 03

Man Posed 04

Man Posed 05



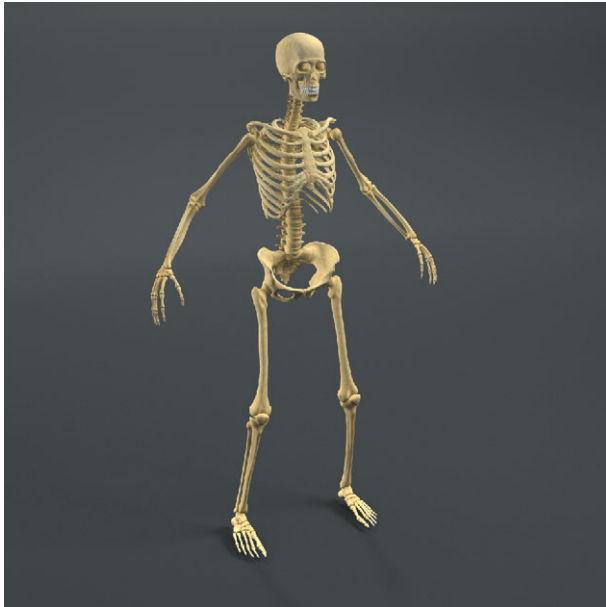

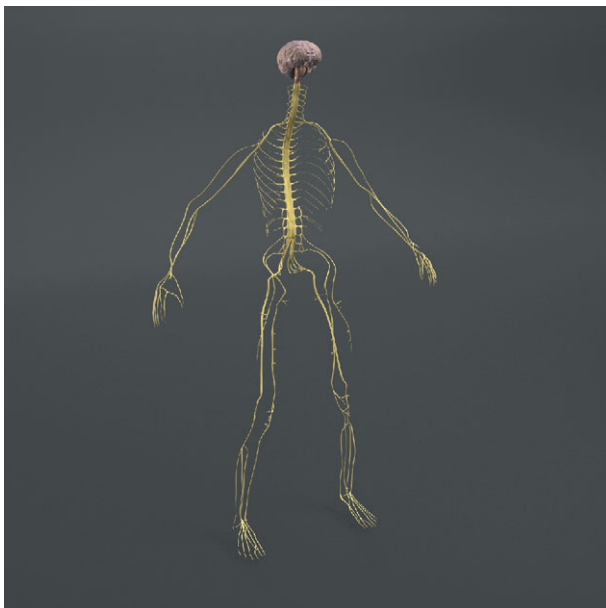

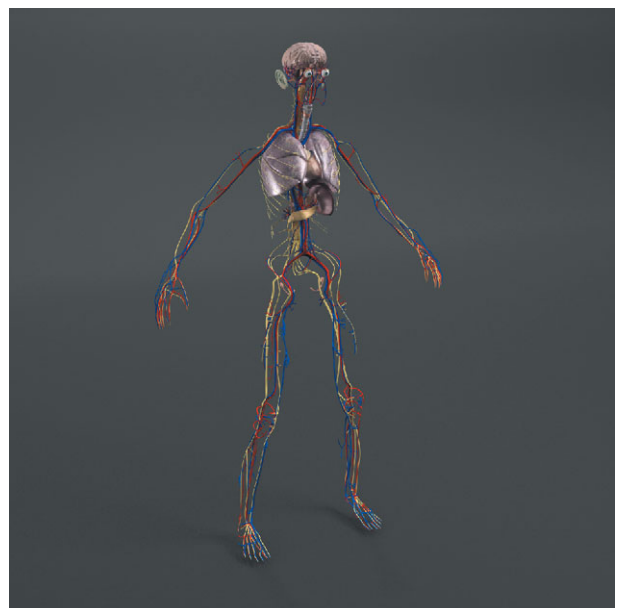

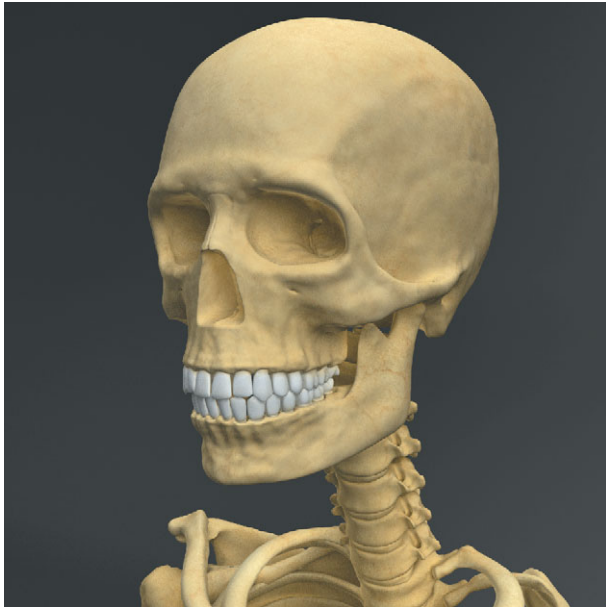

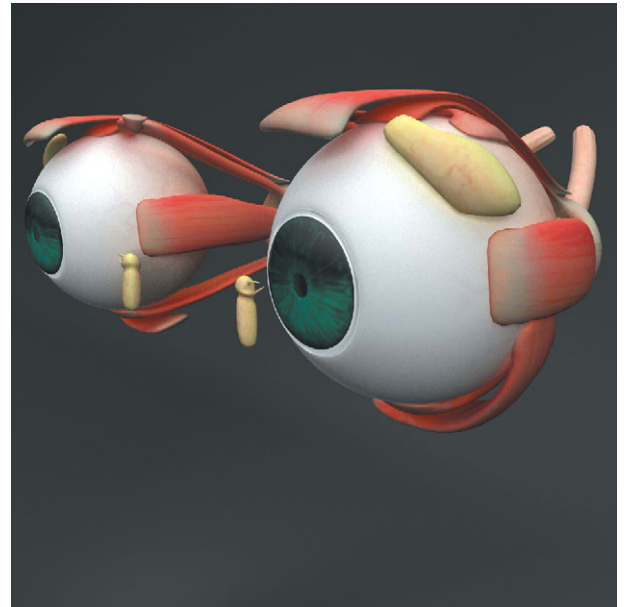

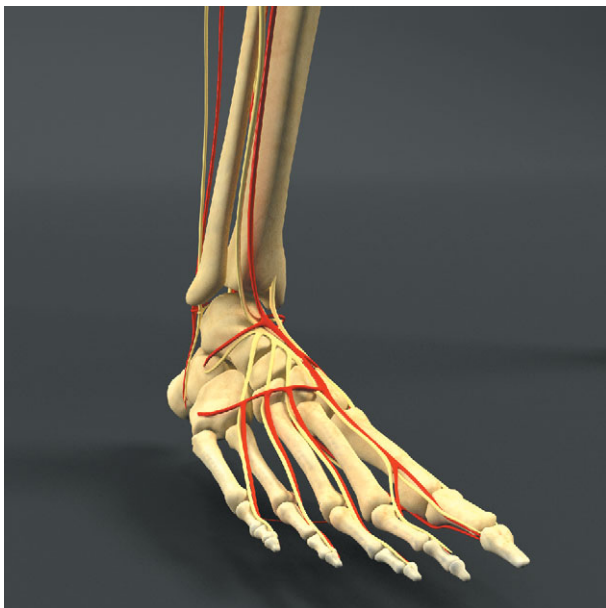

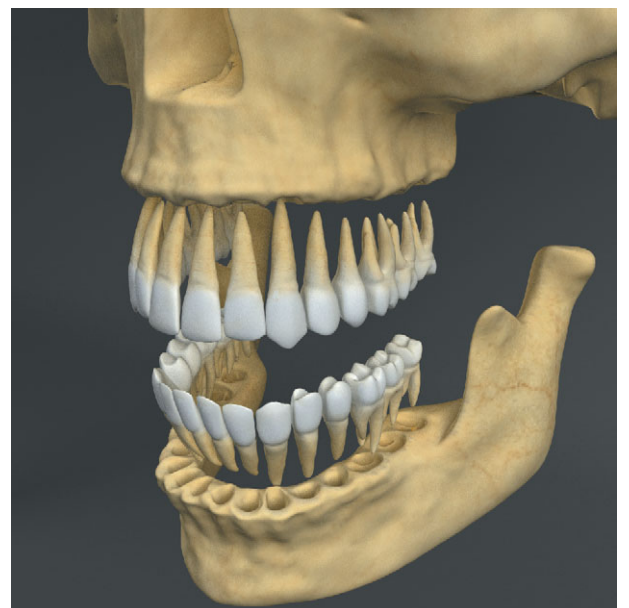

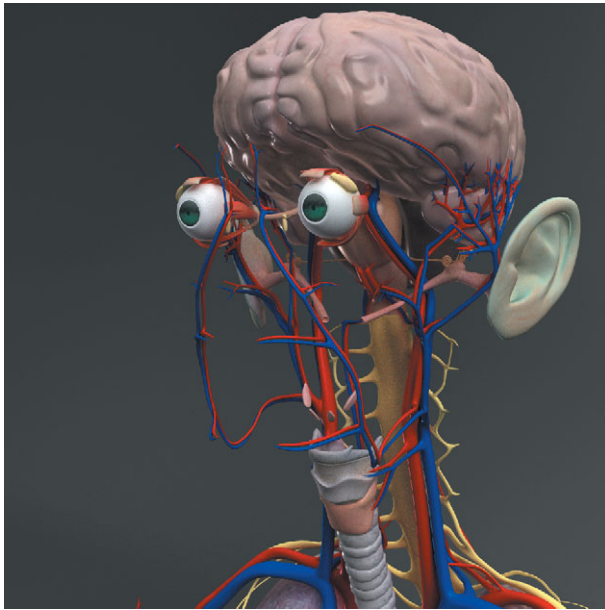

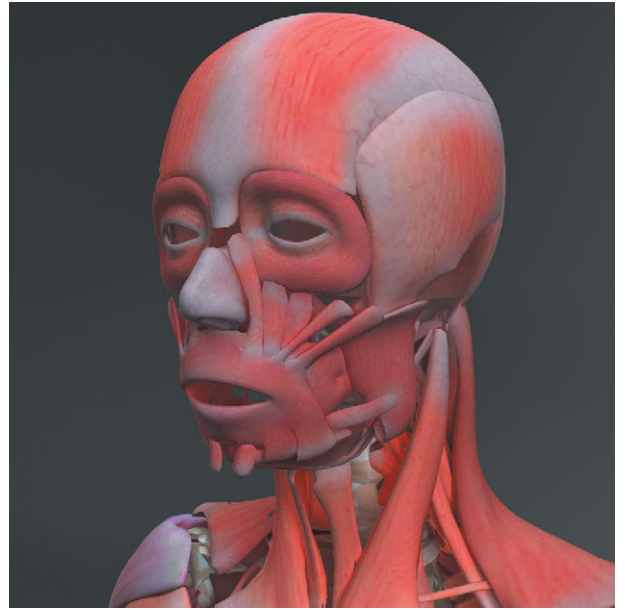

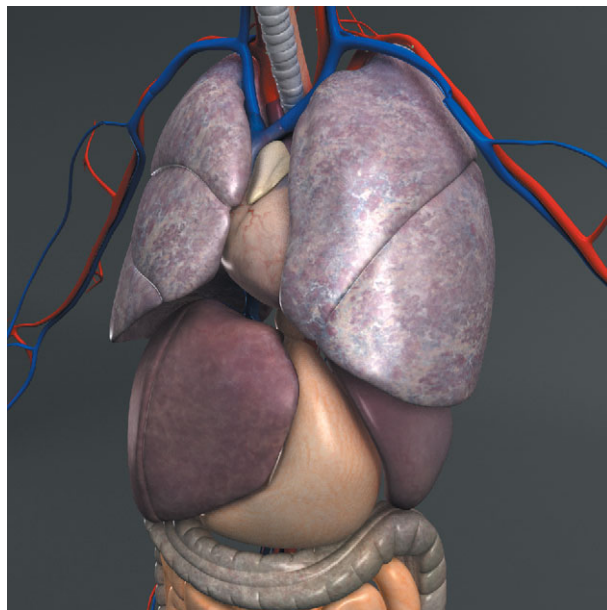

Female\Cardio_Vascular



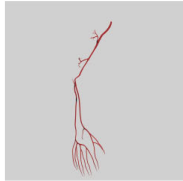

female_arteries_armL



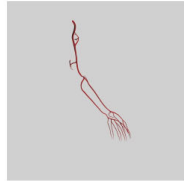

female_arteries_armR



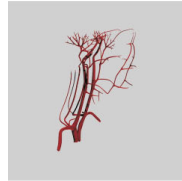

female_arteries_head_thoracic



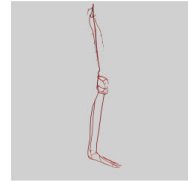

female_arteries_legL



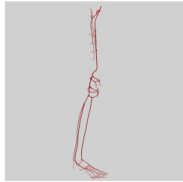

female_arteries_legR



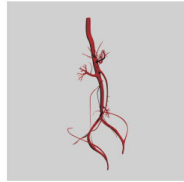

female_arteries_torso



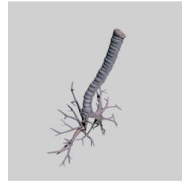

female_bronchus



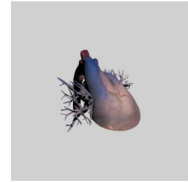

female_heart



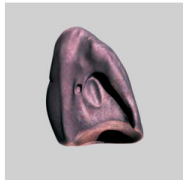

female_lung_L



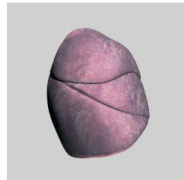

female_lung_R



female_trachea



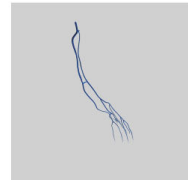

female_veins_armL



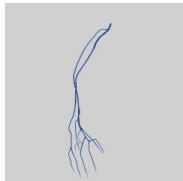

female_veins_armR



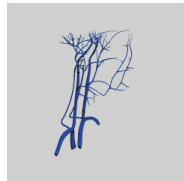

female_veins_head_thoracic



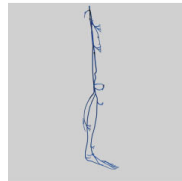

female_veins_legL



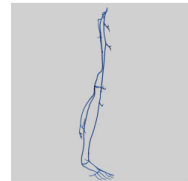

female_veins_legR

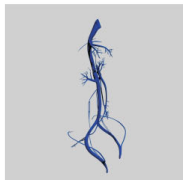

female_veins_torso

Female\Digestive



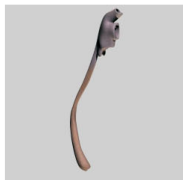

female_esophagus



female_gall_bladder



female_large_intestine



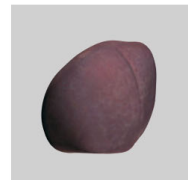

female_liver



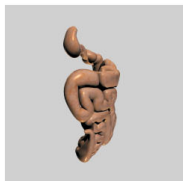

female_small_intestine



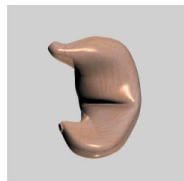

female_stomach

female_tongue

Female\Endocrine



female_adrenal_glands



female_ovaries



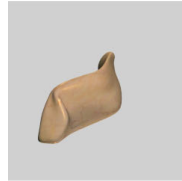

female_pancreas



female_pineal_gland

female_pituitary_gland

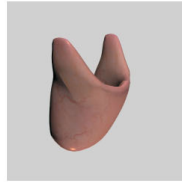

female_thyroid_gland

Female\Lymphatic



female_lymph_nodes_hi



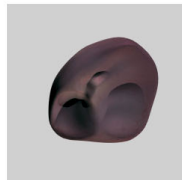

female_spleen

female_thymus

female_tonsils

Female\Musculature



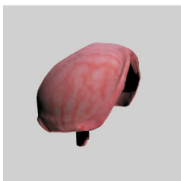

female_abdominal_diaphragm



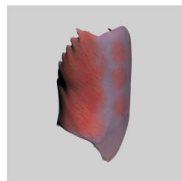

female_abdominal_external



female_abdominal_internal



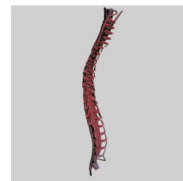

female_back_deep



female_back_intermediate



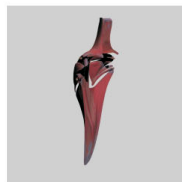

female_back_superficial



female_cartilage_ligaments_armL



female_cartilage_ligaments_armR



female_cartilage_ligaments_legL



female_cartilage_ligaments_legR



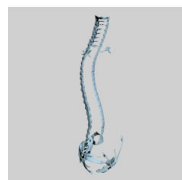

female_cartilage_ligaments_torso



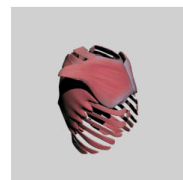

female_chest



female_face



female_foot_musclesL



female_foot_musclesR



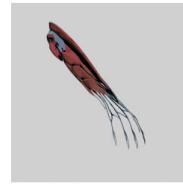

female_forearm_anterior_musclesL



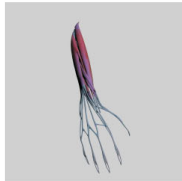

female_forearm_anterior_musclesR



female_forearm_deep_musclesL



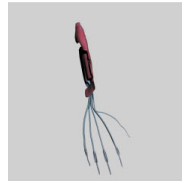

female_forearm_deep_musclesR



female_forearm_posterior_muscles



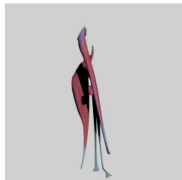

female_forearm_posterior_muscles



female_hand_musclesL



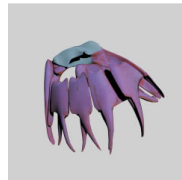

female_hand_musclesR



female_head_neck



female_pelvic_muscles



female_shin_anterior_musclesL



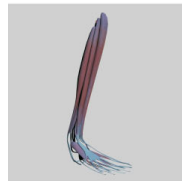

female_shin_anterior_musclesR



female_shin_posterior_musclesL



female_shin_posterior_musclesR



female_shoulder_arm_musclesL



female_shoulder_arm_musclesR



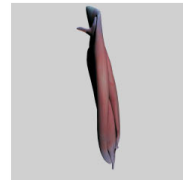

female_thigh_anterior_musclesL



female_thigh_anterior_musclesR



female_thigh_inner_musclesL



female_thigh_inner_musclesR



female_thigh_posterior_musclesL

female_thigh_posterior_musclesR

Female\Nerves



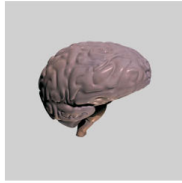

female_brain



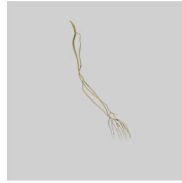

female_nerves_armL



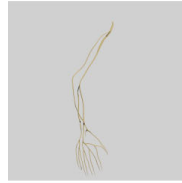

female_nerves_armR



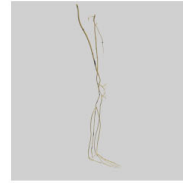

female_nerves_legL



female_nerves_legR

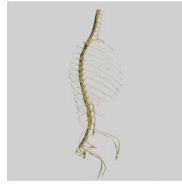

female_spinal_cord

Female\Reproductive



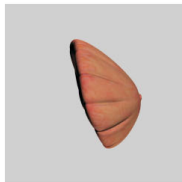

female_mammaryL



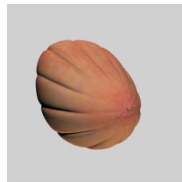

female_mammaryR

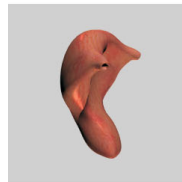

female_vagina_uterus

Female\Sensory



female_ear_cochleaL



female_ear_cochleaR



female_ear_inner_outer_L



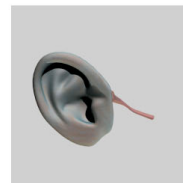

female_ear_inner_outer_R



female_ear_ossiclesL



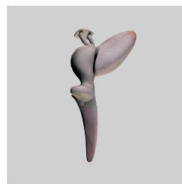

female_ear_ossiclesR



female_ear_tympanic_membraneL



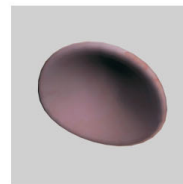

female_ear_tympanic_membraneR



female_ear_vestibulocochlear_nerv



female_ear_vestibulocochlear_nerv



female_eye_corneaL



female_eye_corneaR



female_eye_lacrimall



female_eye_lacrimaR



female_eye_lensL



female_eye_lensR



female_eye_musculatureL



female_eye_musculatureR

female_eye_sclera_optic_nerveL



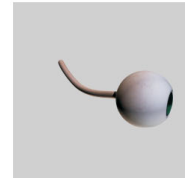

female_eye_sclera_optic_nerveR

Female\Skeleton



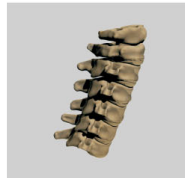

female_cervical_vertibrae



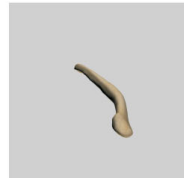

female_clavicleL



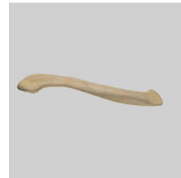

female_clavicleR



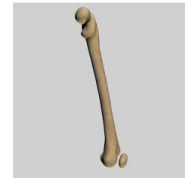

female_femurL



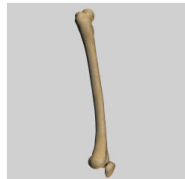

female_femurR



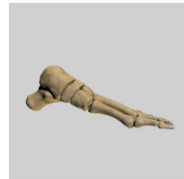

female_footL



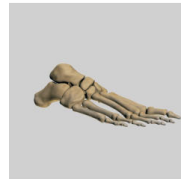

female_footR



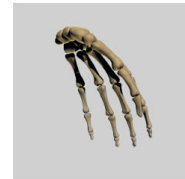

female_handL



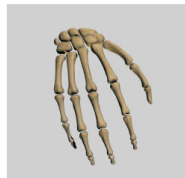

female_handR



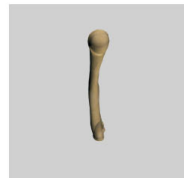

female_humerusL



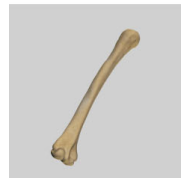

female_humerusR



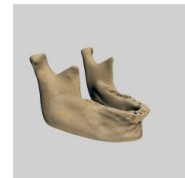

female_jaw



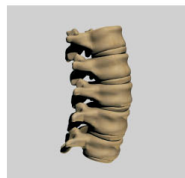

female_lumbar_vertibrae



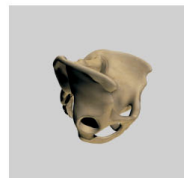

female_pelvis



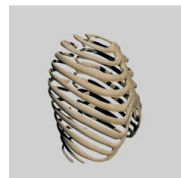

female_ribcage



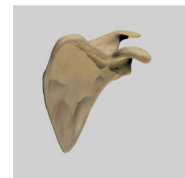

female_scapulaL



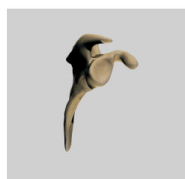

female_scapulaR



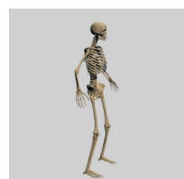

female_skeleton_full



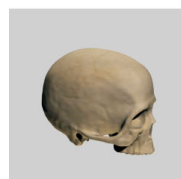

female_skull_hi



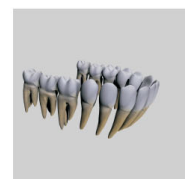

female_teeth_lower



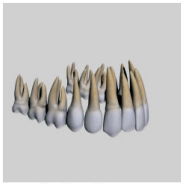

female_teeth_upper



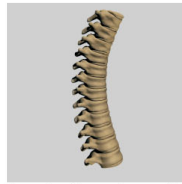

female_thoracic_vertibrae



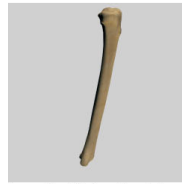

female_tibia_fibulaL



female_tibia_fibulaR



female_ulna_radiusL



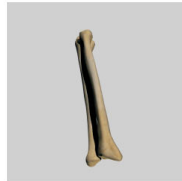

female_ulna_radiusR

Female\Urinary



female_kidney_L



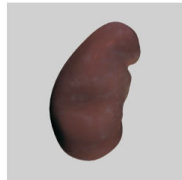

female_kidney_R



female_ureter_L

female_ureter_R

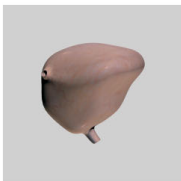

female_urinary_bladder

Male\Cardio_Vascular



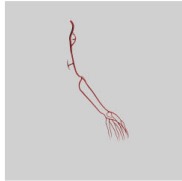

male_arteries_armL



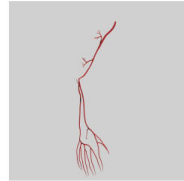

male_arteries_armR



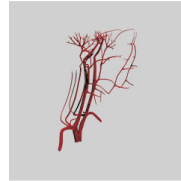

male_arteries_head_thoracic



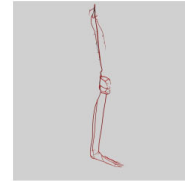

male_arteries_legL



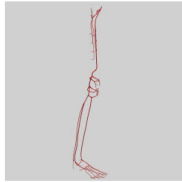

male_arteries_legR



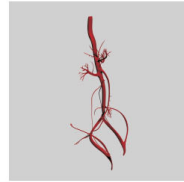

male_arteries_torso



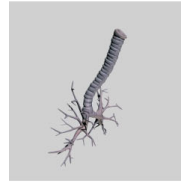

male_bronchus



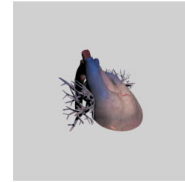

male_heart



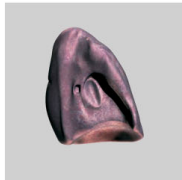

male_lung_L



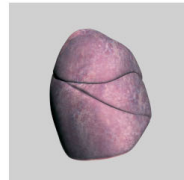

male_lung_R



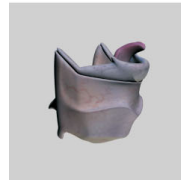

male_trachea



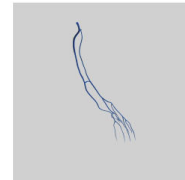

male_veins_armL



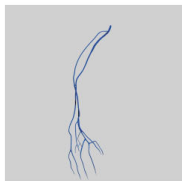

male_veins_armR



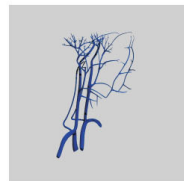

male_veins_head_thoracic



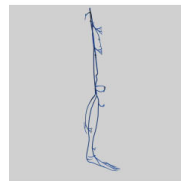

male_veins_legL



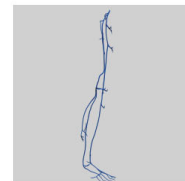

male_veins_legR

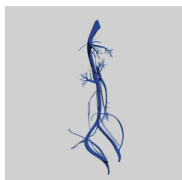

male_veins_torso

MaleDigestive



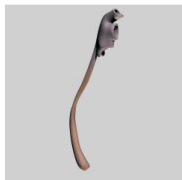

male_esophagus



male_gall_bladder



male_large_intestine



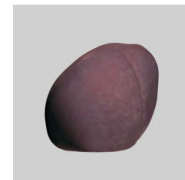

male_liver



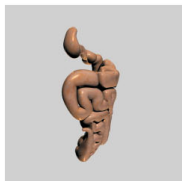

male_small_intestine



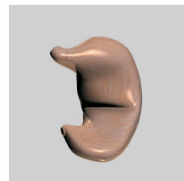

male_stomach



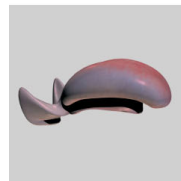

male_tongue

Male\Endocrine



male_adrenal_glands



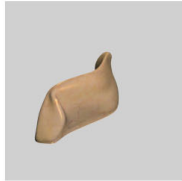

male_pancreas



male_pineal_gland



male_pituitary_gland



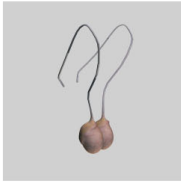

male_testicles

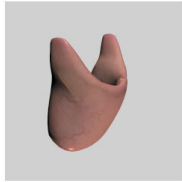

male_thyroid_gland

Male\Lymphatic



male_lymph_nodes_hi



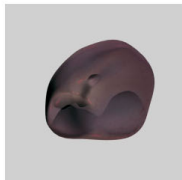

male_spleen



male_thymus

male_tonsils

Male\Musculature



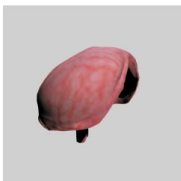

male_abdominal_diaphragm



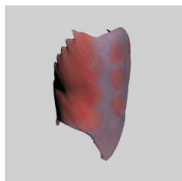

male_abdominal_external



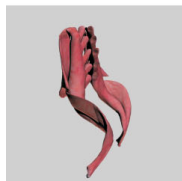

male_abdominal_internal



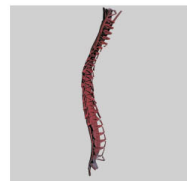

male_back_deep



male_back_intermediate



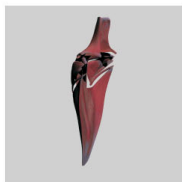

male_back_superficial



male_cartilage_ligaments_armL



male_cartilage_ligaments_armR



male_cartilage_ligaments_legL



male_cartilage_ligaments_legR



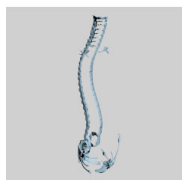

male_cartilage_ligaments_torso



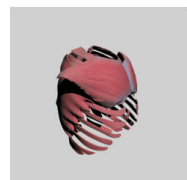

male_chest



male_face



male_foot_musclesL



male_foot_musclesR



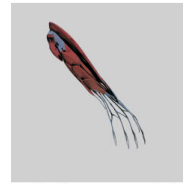

male_forearm_anterior_musclesL



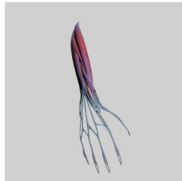

male_forearm_anterior_musclesR



male_forearm_deep_musclesL



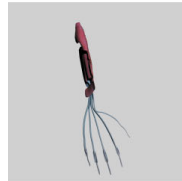

male_forearm_deep_musclesR



male_forearm_posterior_musclesL



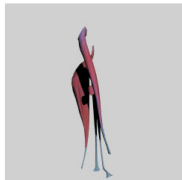

male_forearm_posterior_musclesR



male_hand_musclesL



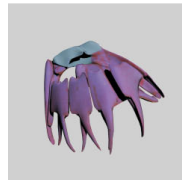

male_hand_musclesR



male_head_neck



male_pelvic_muscles



male_shin_anterior_musclesL



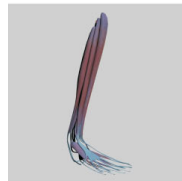

male_shin_anterior_musclesR



male_shin_posterior_musclesL



male_shin_posterior_musclesR



male_shoulder_arm_musclesL



male_shoulder_arm_musclesR



male_thigh_anterior_musclesL



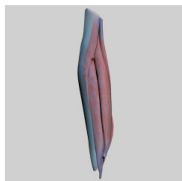

male_thigh_anterior_musclesR



male_thigh_inner_musclesL



male_thigh_inner_musclesR

male_thigh_posterior_musclesL



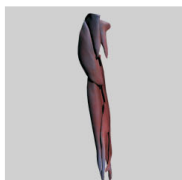

male_thigh_posterior_musclesR

Male\Nerves



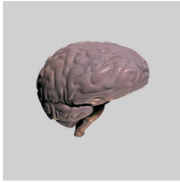

male_brain



male_nerves_armL



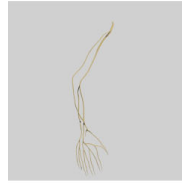

male_nerves_armR



male_nerves_legL



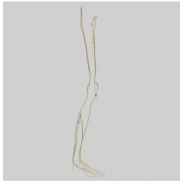

male_nerves_legR



male_spinal_cord

Male\Reproductive



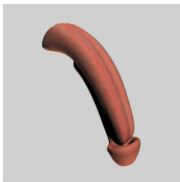

male_penis



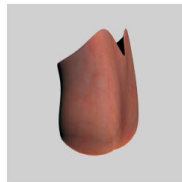

male_scrotum

Male\Sensory



male_ear_cochleaL



male_ear_cochleaR



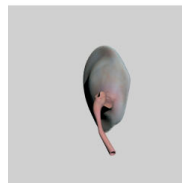

male_ear_inner_outer_L



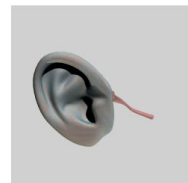

male_ear_inner_outer_R



male_ear_ossiclesL



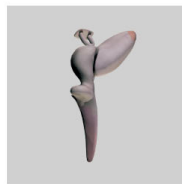

male_ear_ossiclesR



male_ear_tympanic_membraneL



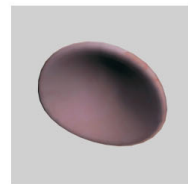

male_ear_tympanic_membraneR



male_ear_vestibulocochlear_nerveL



male_ear_vestibulocochlear_nerveR



male_eye_corneaL



male_eye_corneaR



male_eye_lacrimaL



male_eye_lacrimaR



male_eye_lensL



male_eye_lensR



male_eye_musculatureL



male_eye_musculatureR

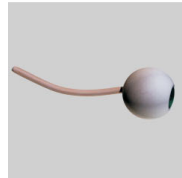

male_eye_sclera_optic_nerveL



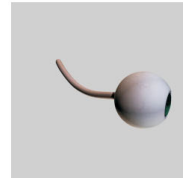

male_eye_sclera_optic_nerveR

Male\Skeleton



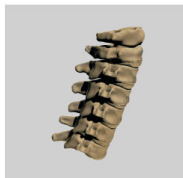

male_cervical_vertibrae



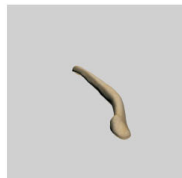

male_clavicleL



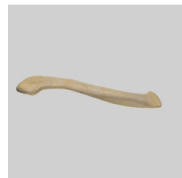

male_clavicleR



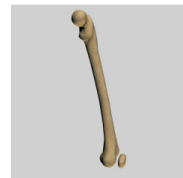

male_femurL



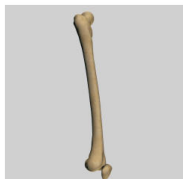

male_femurR



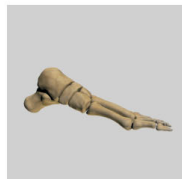

male_footL



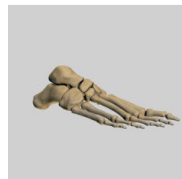

male_footR



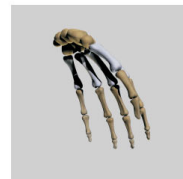

male_handL



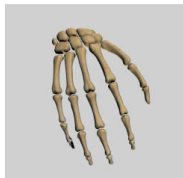

male_handR



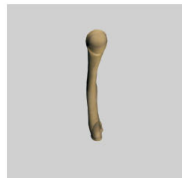

male_humerusL



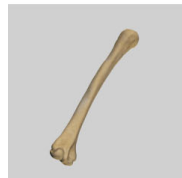

male_humerusR



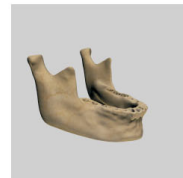

male_jaw



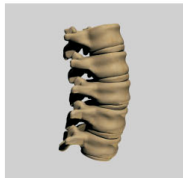

male_lumbar_vertibrae



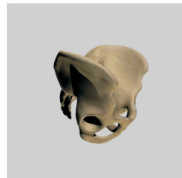

male_pelvis



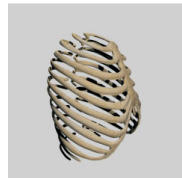

male_ribcage



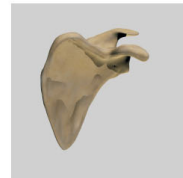

male_scapulaL



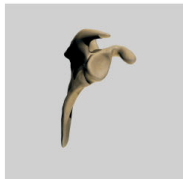

male_scapulaR



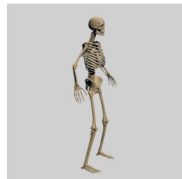

male_skeleton_full



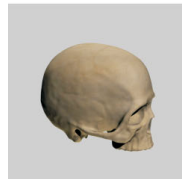

male_skull_hi



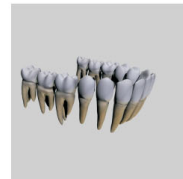

male_teeth_lower



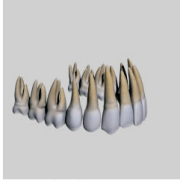

male_teeth_upper



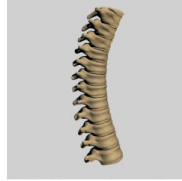

male_thoracic_vertibrae



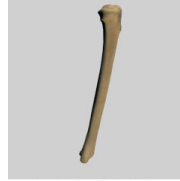

male_tibia_fibulaL



male_tibia_fibulaR

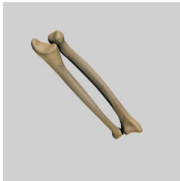

male_ulna_radiusL



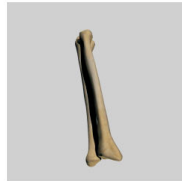

male_ulna_radiusR

Male\Urinary



male_kidney_L



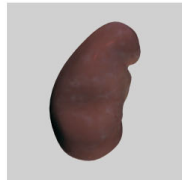

male_kidney_R



male_prostate_gland



male_ureter_L



male_ureter_R



male_urethra



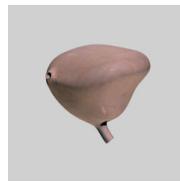

male_urinary_bladder